

ISOLATED OPEN BITE: REHABILITATION WITH FROGGYMOUTH

Dr. Patrick Fellus

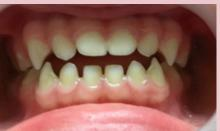

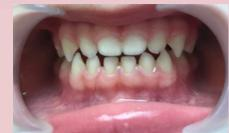

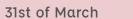

16th of May



SHE WORE THE DEVICE BETWEEN MARCH 31 AND JUNE 1.

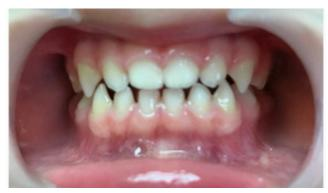

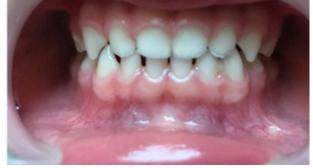

20th of June

11th of October

THE DYSMORPHOSIS CONTINUED TO CORRECT SPONTANEOUSLY, AND THE RESULT OBTAINED ON OCTOBER 11 SUGGESTS A PHYSIOLOGICAL OCCLUSION IN PERMANENT TEETH WITHOUT ORTHODONTIC ADJUSTMENT.

